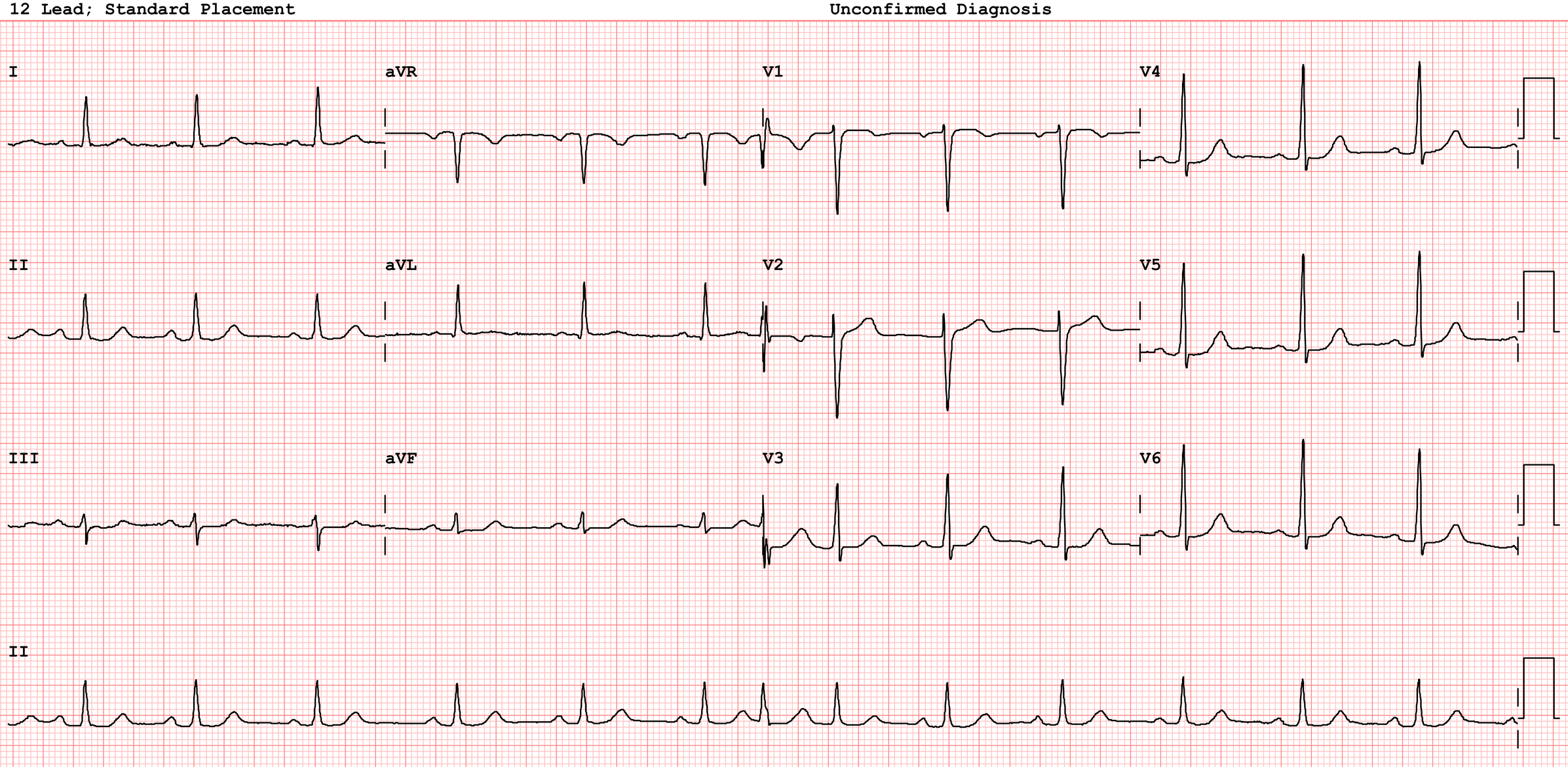
DORI RAJAIAH 10/02/2024 12:01:43

64 Years Male SRINIVASA HEART CENTRE,HNK,WGL.

Rate	75	. SINUS RHYTHM	normal P axis, V-rate 50- 99
RR	800	. VENTRICULAR PREMATURE COMPLEX	V complex w/ short R-R interval
PR	179	. MINIMAL ST DEPRESSION, ANTEROLATERAL LEADS	ST <-0.04mV, I aVL V2-V6
QRSD	85	. BASELINE WANDER IN LEAD(S) V3,V4,V5,V6	
QT	356		
QTcB	398		
QTcF	383		
--AXIS--			
P	41		
QRS	24		
T	50		

- OTHERWISE NORMAL ECG -

12 Lead; Standard Placement Unconfirmed Diagnosis



Device: Speed: 25 mm/sec Limb: 10 mm/mV Chest: 10.0 mm/mV F 60~ 0.15-150 Hz 100B CL P?